

**Original Research Article** 

Received : 02/07/2024 Received in revised form : 11/09/2024 Accepted : 26/09/2024 Keywords: Thoracic Spine Fusion, Vertebral Synostosis.

Corresponding Author: Dr. J.K.Raja, Email: sheraj80@gmail.com

DOI: 10.47009/jamp.2024.6.5.55

Source of Support: Nil, Conflict of Interest: None declared

*Int J Acad Med Pharm* 2024; 6 (5); 298-302



# MORPHOLOGY AND PREVALENCE OF FUSION OF THORACIC VERTEBRAE-A CROSS SECTIONAL STUDY IN SOUTH INDIA

M.Latha<sup>1</sup>, S.Revathi<sup>2</sup>, T.C. Froebel Giftly<sup>3</sup>, J.K. Raja<sup>4</sup>, R. Jenisha Elizabeth<sup>5</sup>

<sup>1</sup>Associate Professor of Anatomy, Government Medical College Dindigul, India.
<sup>2</sup>Assistant Professor of Anatomy, Government Medical College Ariyalur, India.
<sup>3</sup>Assistant Professor of Anatomy, Government Medical College Nagapattinam, India.
<sup>4</sup>Associate Professor of Anatomy, Madras Medical College, Chennai, India.
<sup>5</sup>Assistant Professor of Pathology, Vinayaka Mission's Medical College, Karaikal, India.

#### Abstract

Background: Congenital fusion of vertebrae most commonly involves cervical region, followed by thoracic and lumbar regions. The fusion of thoracic vertebrae can present clinical signs like congenital scoliosis early in life and shortening of trunk with scoliosis and or lordosis in older children. The block vertebrae may cause restricted movements, premature degenerative changes and associated neurological deficits. The symptoms may vary according to the extent and level of vertebral fusion. The thoracic vertebral fusion is often seen associated with ossification of anterior longitudinal ligament in Diffuse Idiopathic Skeletal Hyperostosis (DISH), ankylosing spondylitis, osteochondritis, etc. Awareness of this anomaly is important for correct diagnosis. Materials and Methods: The present study was conducted on 490 dry adult human thoracic vertebrae of unknown age & sex obtained from Government Medical Colleges of South Tamilnadu. Results: In this study the vertebrae were macroscopically observed to find any abnormal fusion between adjacent vertebral bodies, pedicles, laminae, spines or articular processes, transverse processes, shape of vertebral foramen, presence of ossified anterior longitudinal ligament. We found fusion in 6 thoracic vertebrae out of 490 thoracic vertebrae. Conclusion: In the present study we found thoracic fusion incidence 1.22%. The study has provided additional information on the anatomy and morphology of thoracic vertebral fusion with their embryological basis and clinical implications.

### **INTRODUCTION**

The human adult vertebral column usually consists of 33 vertebral segments. The functions of the vertebral column are to support the trunk, to protect the spinal cord and nerves, and to provide attachments for muscles. Vertebral column morphology is influenced externally by mechanical, occupational and environmental factors and internally by genetic, metabolic and hormonal factors. These all affect its ability to react to the dynamic forces of everyday life, such as compression, traction and shear.

A typical vertebra consists of a body, vertebral arch and foramen. The vertebral arch comprises of a paired pedicle, paired laminae, paired superior and inferior articular processes, paired transverse processes and a spinous process. Thoracic vertebrae compose the middle segment of the vertebral column, between the cervical and

lumbar vertebrae. Presence of costal facets on vertebral body and transverse processes differentiates it from other vertebrae. In humans there are 12 thoracic vertebrae among which T1, T9, T10, T11 and T12 are atypical.

Congenital anomalies are common in the vertebral column. Awareness of vertebral anomalies are important to Anatomists, also to clinicians as these anomalies may result in pain, decreased mobility, muscular weakness of limbs and sensory deficits. Various vertebral anomalies of Anatomic interest been reported viz.; occipitalisation, have sacralisation, lumbarisation, absence of posterior elements of vertebral arch and vertebral synostosis. Fusion of vertebra at single or multiple levels is referred to as block vertebrae or spinal fusion or vertebral synostosis. The fusion of two or more vertebrae can be congenital or acquired. The fusion may be congenital due to failure of segmentation of sclerotomes at certain levels at the time of organogenesis, manifesting into Klippel Feil Syndrome or other associated spinal deformities such as scoliosis. Though rare, the acquired fusion of vertebrae is secondary to trauma, tuberculosis or other infections and juvenile rheumatoid arthritis. The surgical fusion of two vertebrae is known as spondylodesis or spondylosyndesis.

Congenital fusion of vertebrae most commonly involves cervical region, followed by thoracic and lumbar regions. The fusion of thoracic vertebrae can present clinical signs like congenital scoliosis early in life and shortening of trunk with scoliosis and or lordosis in older children. The block vertebrae may cause restricted movements, premature degenerative changes and associated neurological deficits. The symptoms may vary according to the extent and level of vertebral fusion.

The thoracic vertebral fusion is often seen associated with ossification of anterior longitudinal ligament in conditions like Diffuse Idiopathic Skeletal Hyperostosis (DISH), ankylosing spondylitis, osteochondritis, etc. Previous authors named the fusion of vertebrae as Klippel Feil Syndrome in cervical region, synspondylism in thoracic region or block vertebrae in lumbar region. Awareness of this anomaly is important for proper diagnosis and management.

# **MATERIALS AND METHODS**

The present study was conducted on 490 dry adult human thoracic vertebrae of unknown age & sex obtained from Government Medical Colleges in Tamilnadu. The vertebrae were macroscopically observed to find any abnormal fusion between adjacent vertebral bodies, pedicles, laminae, spines or articular processes, transverse processes, shape of vertebral foramen, presence of ossified anterior longitudinal ligament.

**Inclusion Criteria:** All intact adult dry vertebrae were included in the present study.

**Exclusion Criteria:** Broken, damaged and neonatal bones were excluded from the study.

# **RESULTS**

In this study we found fusion in 6 thoracic vertebrae out of 490 thoracic vertebrae.

In the first specimen, fusion between two typical thoracic vertebrae present. Vertebral Body completely fused, Laminae partially fused. Vertebral foramen is circular.

In the second specimen, fusion between three typical vertebrae present. Vertebral Body partially fused. Ossification of anterior longitudinal ligament present. Vertebral foramen is circular.

In the third specimen, fusion between two atypical vertebrae T1-T2 present. Vertebral Body partially fused. Laminae, Articular processes and Spinous

processes completely fused. Vertebral foramen is irregular in shape.

In the fourth specimen, fusion between three typical vertebrae present. Vertebral Body partially fused. Vertebral foramen is circular.

In the fifth specimen, fusion between two typical vertebrae present. Laminae, Articular processes were completely fused. Vertebral foramen is circular.

In the sixth specimen, fusion between two typical vertebrae present. Vertebral Body partially fused. Ossification of anterior longitudinal ligament present. Vertebral foramen is circular.

The results were tabulated below for the six fused thoracic vertebrae as follows in Table 1:



Figure 1: Vertebral body-CF



Figure 2a:3 Thoracic vertebrae-Fused



Figure 2b: Ossified Anterior longitudinal ligament



Figure 3a: Laminae, AP, SP-CF

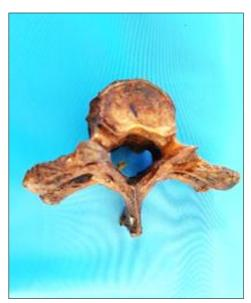

Figure 3b: Irregular vertebral foramen

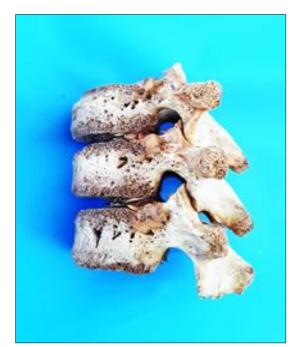

Figure 4a:3 Fused Thoracic vertebrae

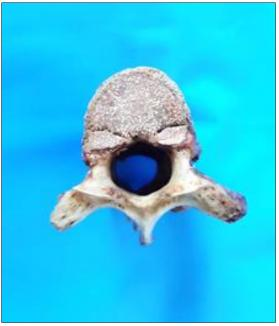

Figure 4b: Circular vertebral foramen





Figure 6: Vertebral body-PF, Ossified anterior longitudinal ligament

able 1: Morp	hological featur	es of fusion of	thoracic verteb	rae			
Fused	No. of	Type of	Site of	Extent o	of fusion	Vertebral	Ossification of
specimen number	vertebrae involved	vertebrae	fusion	CF	PF	foramen	anterior longitudinal ligament
1	Two	Typical	Body, Laminae	Body	Lamina	Circular	Absent
2	Three	Typical	Body	-	Body	Circular	Present
3	Two	Atypical T1-T2	Body, Laminae, AP, SP	Lamina AP, SP	-	Irregular	Absent
4	Three	Typical	Body	-	Body	Circular	Absent
5	Two	Typical	Laminae, AP	Lamina AP	-	Circular	Absent
6	Two	Typical	Body	-	Body	Circular	Present

AP- Articular processes SP- Spinous process CF-Completely fused PF-Partially fused

# DISCUSSION

Incidence of fused thoracic vertebrae varied in literature from 1.6% to 4.16%. In the present study we found fusion in 6 thoracic vertebrae out of 490 thoracic vertebrae 1.22%.

The present study compared with other studies as follows in Table 2:

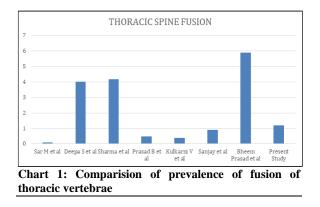

Vertebral synostosis is the hallmark of KFS, a triad of short neck, low posterior hairline and restricted neck mobility.<sup>[11]</sup> Acquired fusion of vertebrae may be differentiated from congenital anomalies by a history of trauma or infection and by x-ray evidence of degeneration of the involved functional spinal unit. The congenital fusions are characterized by absence of the intervertebral disc, or its replacement by a radio opaque line; the 'Wasp-Waist' appearance; smooth intervertebral foramina; a single spinous process for two vertebral bodies; and maintenance of vertebral body height on x-ray examination.

Block Vertebrae results in disturbance in postural biomechanics causing degenerative changes and disc prolapse at the adjoining segments in advanced age. Fusion between the typical thoracic vertebrae and lumbar vertebrae can cause low back pain. Early diagnosis of these anomalies will be helpful in documenting the changes due to an injury, ageing or progression of a degenerative process and also to motivate the patients to change their life styles to lead a normal life.

#### 4.1 Embryological Significance

The vertebrae develop from sclerotome part of the somite, derived from paraxial mesoderm of intraembryonic mesoderm. Migration of sclerotome cells around the neural tube and notochord occurs during the fourth week of the intrauterine life. In due course, the sclerotome part of each somite undergoes a process called re-segmentation. This leads to the formation of definitive vertebra being derived from adjacent sclerotomes. Any defect in the above process can lead to congenital anomalies.<sup>[1]</sup>

Normal segmentation of the sclerotomes is important for the development of a vertebral column. But in certain cases due to decrease blood supply during 3rd to 8th week of intrauterine life the block vertebrae results. Vertebral fusion anomalies are likely to be associated with disturbance of Pax-1 gene expression in the developing vertebral column. A combination of environmental and genetic factors mainly during the 3rd week after conception is thought to be the main causative factor for this anomaly.<sup>[2]</sup>

#### 4.2 Clinical Significance

Anatomically, the intervertebral discs form 1/5th of the vertebral column. Therefore, absence of intervertebral disc leads to shortening of the column and subsequently shortening of the trunk. The thoracic vertebrae and the intervening disc along with the ribs help in maintaining the shape and length of the thorax. Fusion of the vertebrae and the absence of the disc will narrow the thorax that can lead to respiratory distress. Asphyxiating thoracic dystrophy is caused by narrow thorax and short ribs.<sup>[6]</sup>

#### **4.3 Clinical Complications**

Congenital block vertebrae maybe associated with other systemic anomalies that include abnormal spinal curvatures (scoliosis, etc), hemivertebrae, spina bifida, clubfoot, anomalies involving kidney (Unilateral horse shoe kidney, duplicated kidney, etc) and the ribs (cervical rib), cleft palate, respiratory problems, deafness or hearing impairment and cardiac anomalies (congenital heart disease).<sup>[14]</sup>

Various syndromes associated with vertebral fusion are segmentation syndrome with laryngeal malformations, VACTERL (S) (Vertebral, Anal, Cardiovascular, Tracheoesophageal, Renal and Limb abnormalities ± single umbilical artery), MURC (Mullerian duct aplasia, Renal aplasia, Cervicothoracic somite dysplasia).

Pathological causes of fusion of vertebrae are fibrodysplasia, progressive Juvenile Rheumatoid Arthritis, post infectious, post-surgical, post traumatic, etc. The differentiation and resegmentation of vertebrae occurs at the time of organogenesis. It explains the association of vertebral synostosis with cardiac, renal, musculoskeletal and neural abnormalities.

S.NO.	STUDY	<b>THORACIC SPINE FUSION(%)</b>		
1	Sar M et al	0.11		
2	Deepa S et al	4		
3	Sharma et al	4.16		
4	Prasad B et al	0.49		
5	Kulkarni V et al	0.37		
6	Sanjay et al	0.9		
7	Bheem Prasad et al	5.88		
9	Present Study	1.22		

### CONCLUSION

In the present study we found fusion in 6 thoracic vertebrae out of 490 thoracic vertebrae with incidence 1.22%. The study has provided additional information on the anatomy and morphology of thoracic vertebral fusion with their embryological basis and clinical implications. These details are clinically important as they might be associated with genitourinary, neurological and musculoskeletal abnormalities.

### REFERENCES

- Inderbir Singh, Pal GP. Human Embryology. 8th ed. India: Mac Millan Publishers Limited; 2007. p. 116.
- Datta AK. Essentials of Human Embryology. 6th ed. Kolkata: Current Books International; 2010. p. 278.
- Kulkarni V, Ramesh BR; A spectrum of vertebral synostosis. International Journal of Basic and Applied Medical Sciences, 2012; 2(2): 71-77.
- Erdil H, Yildiz N, Cimen M. Congenital fusion of cervical vertebrae and its clinical significance. Journal of Anatomical Society of India, 2003;52(2):125127

- Al Kaissi A, Ghachem MB, Nassib N, Ben Chechida F, Kozlowski K; Spondylo carpotarsal synostosis syndrome (with a posterior midline unsegmented bar). Pub Med Skeletal Radiology, 2005; 34(6): 364-6.
  Sharma M, Baidwan S, Jindal AK, Gorea RK; A study of vertebral
- Sharma M, Baidwan S, Jindal AK, Gorea RK; A study of vertebral synostosis and its clinical significance. J Punjab Acad Forensic Med Toxicol., 2013; 13(1): 20-23.
- Vadgaonkar R, Murlimanju BV, Pai MM, Prabhu LV, Madhyastha S; Synostosis of dorsolumbar spine: an anatomical investigation with emphasis on clinical and embryological details. Clinical Ter., 2013; 164(6):513-7.
- Bethany MU, Mette NC; A Sequential developmental field defect of the vertebrae, ribs and sternum in a young woman of the 12th century AD. American Journal of Physical Anthropology, 2000; 111: 355-367.
- Standring S; The Back. In Gray's Anatomy- The Anatomical Basis of Clinical Practice. 40th edition, Churchil Livingstone Elsevier, Spain, 2008; 719-720.
- Thomas D, Kulkarni BG; A case of fusion of thoracic vertebra. Journal of Ayurveda and Holistic Medicine, 2013; 1(5): 23-26.
- Fernandes T, Costa C; Klippel-Feil syndrome with other associated anomalies in a medieval Portugese skeleton (13th – 15th century). J Anat., 2007; 211:681-685.
- 12. Victor's Notes; Cranial and vertebral anomalies. Dev 9(1) updated by May 13, 2010.
- Clarke RA, Catalan G, Diwan AD, Kearsley JH; Heterogeneity in Klippel-Feil syndrome: a new classification. Paediatric Radiology, 1998; 28: 967-974.
- Kulkarni V, Ramesh BR; A spectrum of vertebral synostosis. International Journal of Basic and Applied Medical Sciences, 2012; 2(2): 71-77.
- Nazeer M et al., Fusion of Typical Thoracic Vertebrae: A Case Report. Sch. J. App. Med. Sci. 2015; 3(1A):24-28.